

Anatomical Variations of Paranasal Sinuses Gender and Age Impact



Ibrahim Sumaily*, Saud Aldhabaan and Jibril Hudise

Otorhinolaryngologist, Asir Central Hospital, Saudi Arabia

Submission: February 21, 2018; **Published:** March 23, 2018

***Corresponding author:** Ibrahim Sumaily, Otorhinolaryngologist, Asir Central Hospital, Saudi Arabia, Tel: +966504621902,
Email: sumaily.i@gmail.com

Abstract

Introduction: Anatomical variations are very important to be identified when planning a paranasal sinus (PNS) surgery. There is lack of studies among Saudi Arabia population in this entity to compare the findings among the main districts of the country. Herein we studied the incidence of different variations that should be evaluated preoperatively in the southern region of Saudi Arabia.

Method: A Cross-Sectional study. We reviewed the records of 420 adult patient who underwent computed tomography of PNS for different indications. We applied inclusion and exclusion criteria on them. The gender and age group variations evaluated and discussed. The findings compared to the literature. The data analysis done with SPSS v22.

Result: 293 met our inclusion criteria. The deviated nasal septum found in 30.7%, Concha bullosa was present in 24.2%, superior turbinate pneumatization in 1.7%. Paradoxical middle turbinate in 9.5%, crista gali pneumatization in 8.7%, uncinata process attachment to lamina papyrea in 73.7%, frontal sinus was hyperpneumatized in 26.3%, frontal air-cell in 25.9%, supraorbital air-cell in 37.5%, Onodi cell in 31.4%, Haller cell in 25.9%, sphenoid sinus hyperpneumatization in 24.2%, anterior ethmoid artery running within the sinus cavity in 29.4%, posterior ethmoid artery running within the sinus cavity in 5.5%, type II depth of cribriform plate in 45.4%, carotid artery dehiscence in 20.8%, optic nerve was dehiscence in 15%, sphenoid intersinus septum was attached to the carotid canal in 16.4%, and to optic canal in 29.7%.

Conclusion: The anatomical variations of nose and paranasal sinuses found to be different among regions and countries. We found differences in the neurovascular dehiscences, frontal sinus hyperpneumatization, supraorbital ethmoid air-cell, sphenoid sinus lateral pneumatization and age group differences. These are very important difference and should be evaluated carefully before starting a sinus surgery to avoid complications and incomplete surgery.

Keywords : Anatomical variation; Paranasal sinuses; Endoscopic surgery

Introduction

Anatomical variations are very important to be known, considered, and well identified in any surgical procedure, especially when planning fine surgeries. The endoscopic sinus surgery is one of those very fine surgeries. Knowing the different anatomical variations of the PNS is crucial for doing this surgery. As it is well known, there is a lot of racial variation among individuals. The English literature is rich in the description of anatomical variation of paranasal sinuses, but there is lack of such studies among Saudi Arabia population. Also, there is lack in studies tackling the age groups and gender differences in these variations. Herein we studied the incidence of different variations that can be evaluated radio logically and to be considered surgically, in the southern region of Saudi Arabia to specify any racial or age groups differences and emphasize on their clinical importance.

Method

A cross sectional study. We reviewed the records of 420 adult patients who underwent computed tomography (CT) for nose and paranasal sinuses for different indications between 2010-2015 in Asir Central Hospital. We included young adults to elderly Saudi patients, almost all from the southern provinces of Saudi Arabia, with CT cut thickness is 1milli meter or less. We excluded Non-Saudi candidates, and those who have a disease, trauma or surgery that disturbed their normal anatomy. The candidate's gender and age considered. The age groups distributed according to A novel method for human age group classification based on Correlation Fractal Dimension of facial edges in which 15-30 years old is young adult, 31-50 years is middle-aged adults and 51 and more years old is senior adult [1-5]. The various clinically relevant anatomical variations

assessed, correlated to the age groups and genders and the findings compared with the results of previous local, domestic, and international studies results. Those variations which are significantly different than what is recorded in the literature are highlighted. SPSS v.22 is used for data analysis.

Result

Out of 420 candidates, 293 met our criteria. 49.8% males and 50.2% females. Ages ranged between 15 and 87 years with mean of 37.8, median 35 and standard deviation 14.6 years. Most of our candidates are young and middle-aged adults, 80.9%. Deviated nasal septum found to be present in 30.7%, mainly to right side (16%). Among the age and gender groups it was highest in young adult female group (35.9%). The concha bullosa seen in 24.2%, of them 11.9% unilateral in the right

side, 11.9% bilateral and 0.3 unilateral in the left side. It is less frequent in senior adults than the other age groups. Basal lamella pneumatization found in 3.1% (Figure 1). The superior turbinates were pneumatized in 1.7%, all of them were having bilateral findings and 80% of them are males. Not seen in senior adults (Figure 2). The crista gali was pneumatized in 8.7%, of them 69.6% are males [6,7]. Crista gali pneumatization was associated with hyperpneumatized frontal sinus. It was higher among senior adult age group, 14.3% (Figure 3). The middle turbinate found to be paradoxical in shape in 9.5%, bilateral in 7%. No gender or age group variations. No significant gender or age group variation (Figure 4). Uncinate process was attached to lamina papyreia in 73.7%, middle turbinate 17.4% (22.4% among females), skull base 8.9% (10.3% among males). No significant age group variation (Figures 5a & 5b) [8].

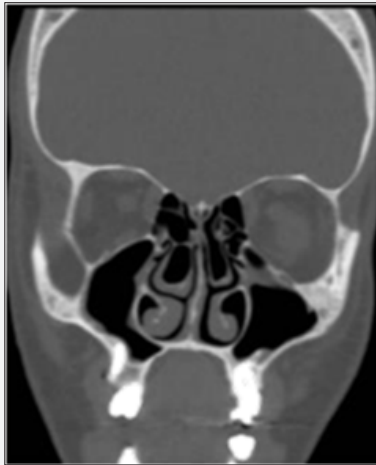

Figure 1 : shows bilateral concha bullosa with pneumatization extending to the basal lamella.



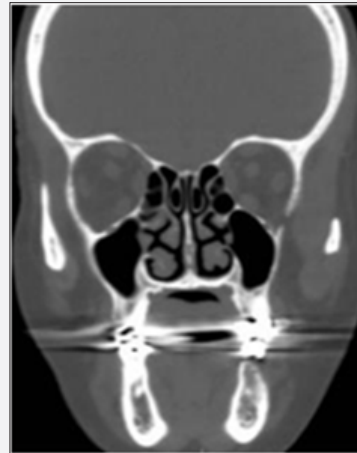

Figure 2 : shows bilateral superior turbinates pneumatisation.

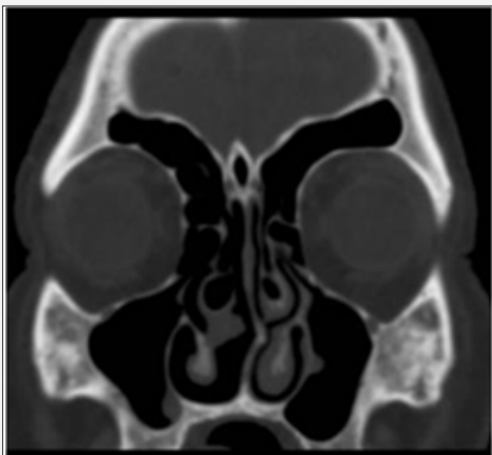

Figure 3 : shows Crista gali pneumatization associated with hyperpneumatized frontal sinus, supraorbital ethmoid air cells, bilateral concha bullosa with lamellar pneumatization and right paradoxical middle turbinate.

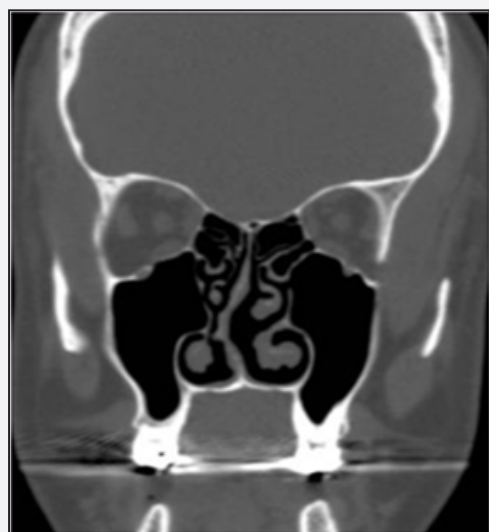

Figure 4 : shows bilateral paradoxical middle turbinates.

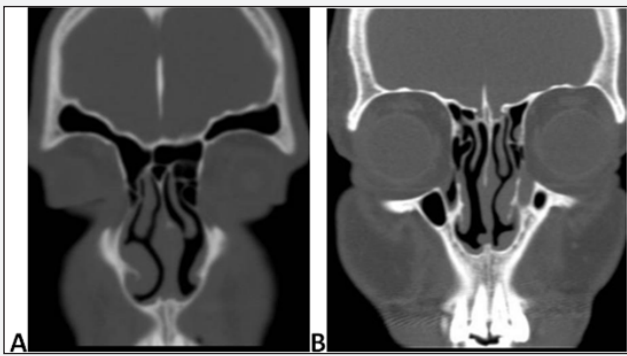

Figure 5 : shows the Uncinate process attached to the middle turbinate (A) and skull base (B).

The frontal sinus was hypoplastic in 10.2% (15.6% among females), and hyperpneumatized in 26.3% with higher incidence in males and middle-aged adult age group (35.6% among males and 31.5 among middle age adults) (Figure 6). The frontal air-cell

found to be present in 25.9%. Type I frontal air cell was the most prevalent (24%) followed by type IV frontal air-cell (14%, with higher incidence in senior adults, 23.2%). No significant gender variations (Figure 7). The supraorbital air-cell was present in 37.5% (47.3% among males and 27.4% among young adults and 51.8% among senior adults) (Figure 8). The Onodi air-cell, the most posterior posterior ethmoid air cell, found to be present in 31.4%. No significant gender or age group variation (Figure 9). The Haller air-cell, the anterior ethmoid air cell that lies in the orbital floor; found to be present in 25.9%. No significant gender or age group variation (Figure 10). The sphenoid sinus lateral pneumatization in 24.2% [9-12]. While the conchal type in 1% only. The sinus is relatively smaller in senior adult age group. No significant gender variation (Figure 11). The anterior ethmoid artery was protected with bony canal within the roof in 37.5%, superficial on the sealing in 33.1%, and within the sinus cavity with very thin or no bony protection in 29.4%. In senior adult age group, 44.6% has the artery running within the sinus cavity [13]. No significant gender variation (Figure 12).

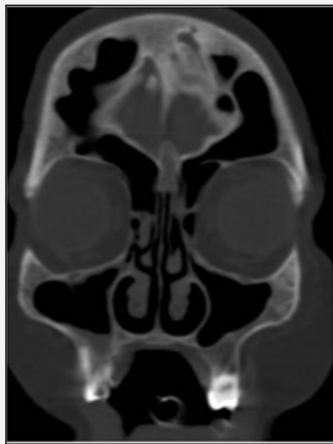

Figure 6 : shows hyperpneumatized frontal sinus.



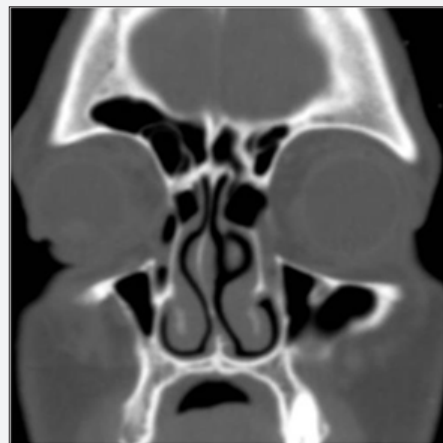

Figure 7 : shows type IV frontal air-cell.



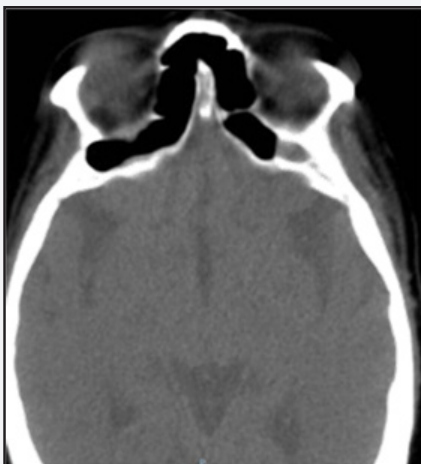

Figure 8 : shows bilateral supraorbital air-cell extending retroorbitally.



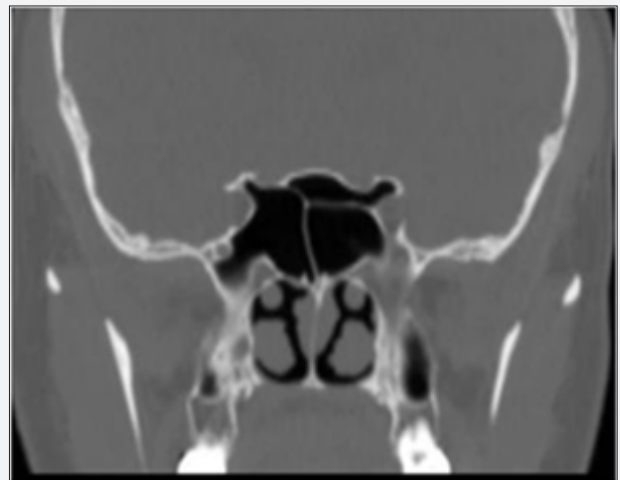

Figure 9 : Shows left Onodi air-cell.



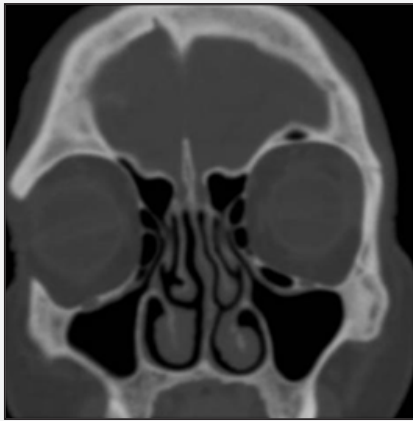

Figure 10 : Shows Haller air-cell.

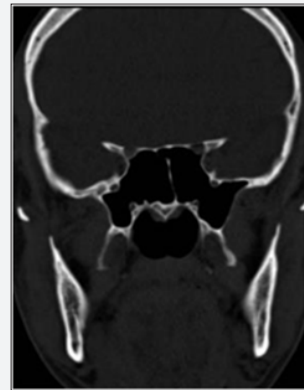

Figure 11 : Shows bilateral hyperpneumatized sphenoid sinuses.



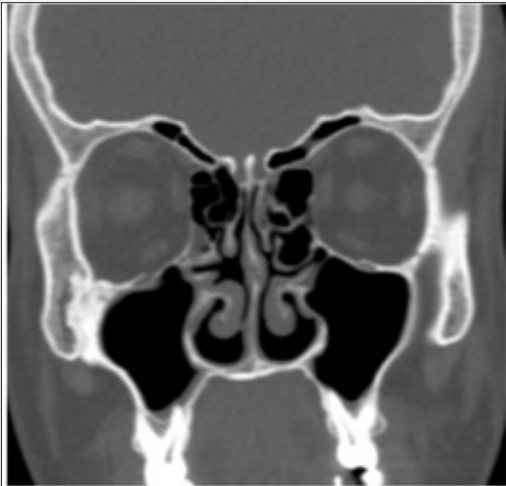

Figure 12 : Shows the anterior ethmoid arteries passing within the anterior ethmoid air-cells.

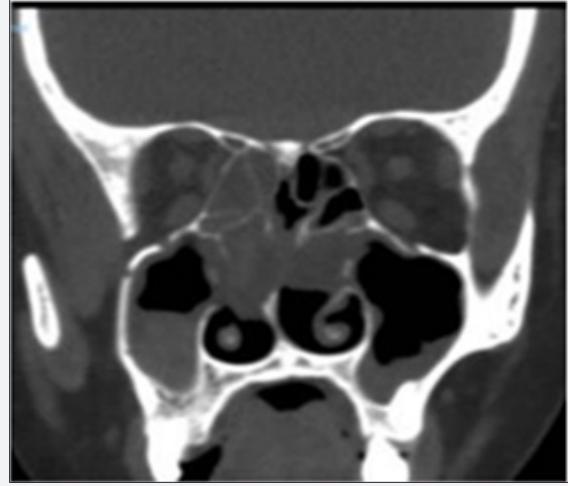

Figure 13 : Shows the posterior ethmoid artery passing within the posterior ethmoid air-cells.

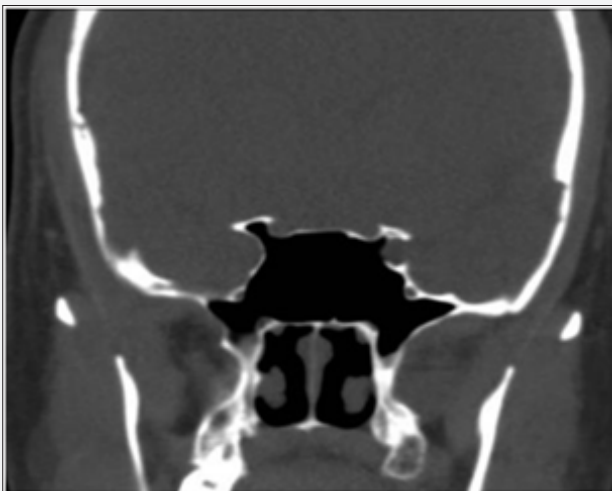

Figure 14 : Shows the carotid artery projecting partially into the sphenoid sinus cavity without bony partition.



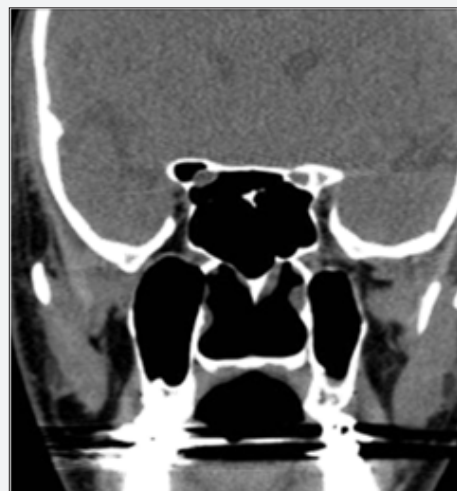

Figure 15 : Shows the optic nerve passing within the sphenoid sinus without bony partition.

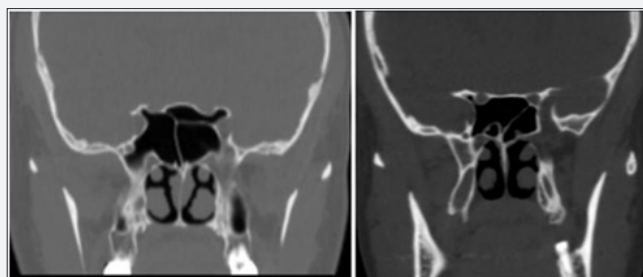

Figure 16 : shows the sphenoid sinus septum attached to the optic nerve (a) and the bony partition between Onodi cell and the sphenoid sinus attached to the carotid artery.

The posterior ethmoid artery was protected with bony canal within the roof in 66.9% and superficial on the sealing in 27.6 within the sinus cavity with or without bony protection in 5.5% (6.8% among males). In senior adult age group, 10.7% has the artery running within the sinus cavity (Figure 13). The depth of cribriform plate (Keros classification) was type II in 45.4%, type I in 33.4%, type III in 12.6% and asymmetrical in 8.5%. No significant gender or age group variation [14]. The carotid artery was dehiscient in 20.8%, the artery was bulging into the sinus cavity in 6.8%. No significant gender or age group variation (Figure 14). Optic nerve was dehiscient in 15%, of them 6.7% the nerve was bulging into the sinus cavity. No significant gender variation. The incidence of bulging nerve into the sinus cavity is less frequent in the senior adult age group (3.6%) (Figure 15). The sphenoid intersinus septum was attached to the carotid canal in 16.4%, and to optic canal in 29.7%. Among the senior adult age group, it is attached to the carotid canal in 26.8%. No significant gender variation (Figure 16a & 16b).

Discussion

Sino nasal anatomy is very complex clinically and radio logically. What makes it more complex is the wide variety of anatomical variations that may influences the path physiology and the surgical procedures in this area [15]. Therefore, it needs to be well understood by the surgeon. Endoscopic sinus surgery is a fine procedure, in which the surgeon should be meticulous and well oriented about each part of this complex

anatomy. The English literature is rich in the description of anatomical variation of paranasal sinuses, but there is lack of such studies among Saudi Arabia population. Studying and reporting these variations in our society should be helpful for otorhinolaryngologist to consider those variations while dealing with their patients in our region and for planning the surgical interventions on them. In the human being, 4 pairs of paranasal sinus are there. Embryo logically developing in this sequence, ethmoid, maxillary, sphenoid, and frontal. These sinuses have different extent of development and pneumatization, and variable relations with the surrounding structures, especially orbit and skull base. Also the lateral nasal wall composed of three turbinate’s, uncinata process and perpendicular plate of palatine bone. Each of these structures has variant relations with sinuses, orbit and skull base [16,17].

The imaging investigation, CT as a gold standard, for the anatomical variation of the paranasal sinuses is very important these variations and in correlating them with the inflammatory changes of the paranasal sinuses. Also it is very important for planning any surgical intervention. Inadvertent violation of the cribriform plate may cause CSF leak, direct penetration trauma to the dura, serious intracranial and intracerebral complications [2,3]. In the regional and domestic literature, three studies published tackling these variations. One of them in eastern province of Saudi Arabia evaluated 121 candidates for these variations and concluded that there is a difference in the prevalence of some variants among Saudi population compared with other study groups [4]. Another domestic study conducted in Oman and concluded that type 3 olfactory fossa (low lying cribriform plate) is present in more than the third of the Omani population. This is in contrast to the Caucasian and Indian populations where type 1 and type 2 are more common, respectively [5]. Nouarei et al. studied 278 patients in 2009 for the incidence of anatomical variations and concluded that there is no relationship between anatomic variations of the bony structures and the risk to develop mucosal disease of the sinus but they cannot exclude the potential impact on the safety of the surgery. Therefore, these anatomic variations need to be assessed in the preoperative evaluation [6] (Table 1).

Table 1: Showing the various anatomical variation that we reported in our research and comparison of the most recent and relevant local, domestic and international studies.z

Study Anatomical Variation %	Perez-Pinas et al. [7]	Badia et al. [8]	Badia et al. [8]	Lerdlum & Vachira-nubhap [9]	Dua et al. [10]	Caughey et al. [11]	Mazza et al. [12]	Nouarei et al. [6]	Al-Qudah [13]	Mamatha et al. [14]	Fadda et al. [15]	Adeel et al. [16]	Al-Abri et al. [5]	Roman et al. [17]	Alrumaih et al. [4]	Sumaily et al [urrent study]
Year	2000	2005	2005	2005	2005	2005	2007	2009	2010	2010	2012	2013	2014	2015	2016	2017
Country	Spain	Hong Kong	United Kingdom	Thailand	India	USA	Italy	United Kingdom	Jordan	India	Italy	Pakistan	Oman	Romania	Saudi Arabia	Saudi Arabia
Number of candidates	110	100	100	133	50	250	100	278	110	40	200	77	360	130	121	293

DNS	58	15	33	56.4	44	-	-	-	43	65	82	26	80	-	-	30.7
concha bullosa	24.5	9.5	31	14.3	16	27.4	29	35.4	62	15	2.8	18.2	49	35.3	55.4	24.2
Basal lamella pneumatization	15.7	-	-	-	-	-	-	-	-	-	-	-	-	-	-	3.1
superior turbinates pneumatization	-	-	-	-	-	-	-	-	25	-	-	-	1.4	-	-	1.7
crista gali pneumatization	-	-	-	-	-	-	-	-	28	-	13.6	-	0.3	-	89.2	8.7
Paradoxical middle turbinate	5	6.5	22	5.3	10	-	11	0.7	18	-	6.4	14.3	13	8	12.4	9.5
Uncinate process attachment	-	-	-	-	-	-	-	-	-	LP 40	-	-	-	SB 46	-	LP 73.7
Frontal sinus hyperpneumatization	-	-	-	-	-	-	-	-	-	-	2.1	-	-	-	-	26.3
Frontal air cell	-	-	-	-	-	-	-	-	-	-	Type I	-	-	-	Type I	Type I
supraorbital air-cell	-	2	17	-	-	-	-	6.1	-	-	-	-	13	-	-	37.5
Onodi cell	10.9	33	17	-	3	-	9	4.7	-	-	8.5	6	7.5	8	35	31.4
Haller cell	45	5	15	9.4	16	27	5	12.2	20	17.5	22.8	9.1	24	25	39.7	25.9
Sphenoid lateral pneumatization	-	12	6	-	-	-	-	11	-	-	-	-	-	-	-	24.2
Anterior ethmoid artery	-	-	-	-	-	-	-	-	-	-	-	-	Bony canal 14	-	-	In the sinus 29.4
Posterior ethmoid artery	-	-	-	-	-	-	-	-	-	-	-	-	-	-	-	In the roof 66.9
Keros classification	-	Type I 29	Type I 27	-	-	-	-	Type I 92	-	-	Type I	-	Type 3 36	Type IV	Type II 52.9	Type II 45.4
Carotid artery dehiscence	-	0	3	-	-	-	-	-	-	-	-	-	-	-	1.7	20.8
Optic nerve dehiscence	-	0	2	-	-	-	-	-	-	-	-	-	0.8	-	-	15
Sphenoid septum direction	-	Carotid 35	Carotid 36	-	-	-	-	-	-	-	-	-	Carotid 0.8	-	-	Optic 29.7

In the literature, up to our knowledge, no study assessed the gender and age group relation to these anatomical variations in details. In our study there is lower incidence of deviated nasal septum in comparison to other studies. This can be explained by the inclusion criteria which mandate a thin cut CT scan. This study is not used to assess the incidence of deviated nasal septum. May be for the same reason, in the literature some studies have nearly same incidence [8,16].

The incidence of concha bullosa is almost the half of what mentioned in the local and domestic studies. But in comparison to the overall reviewed papers it is around the mean. The middle turbinate lamellar pneumatization is not mentioned in most of the reviewed papers. Among

the recent studies only one study reported it is incidence which is five time the incidence we found in our candidates. Superior turbinate pneumatization is not studied well also. In the recent studies, only two studies reported its incidence with great difference between the findings although both are domestic studies [5, 13]. In our study its nearly the same as the finding in Oman study [5].

Crista gali pneumatization is mentioned in four studies in the literature [4,5,13,15]. Our finding is much less than the finding of Alrumaih et al which was conducted in the eastern region of our country. The other three studies reported variable incidences. The paradoxical middle turbinate was tackled in many studies with no much variable findings.

In our studies its found to be around the average of other studies findings. The uncinata process attachment is not clearly mentioned in most of the studies. Two studies reported the higher incidence of attachment type of uncinata process [14,17]. In our studies the incidence of attachment to lamina papyrea is higher than what is reported in the other studies. This type of uncinata process is associated with drainage of frontal sinus into the middle meatus directly, which is theoretically associated with better drainage of frontal sinus.

Among the recent studies on various anatomical variations of paranasal sinuses, the frontal sinus hyperpneumatization is mention in one study only [15]. In our study, there is much higher incidence of frontal sinus hyperpneumatization extending to the level of the mid-globe and even beyond. The frontal air-cell found to have same predominance of type I. But we found a higher incidence of type IV cells in our candidates. The supraorbital air-cell is reported in three studies [6,5,8]. In our sample, there is much higher incidence of this type of anterior ethmoid air-cells. This is very important to be evaluated as hidden disease can be missed there leading to persistence or recurrence of the symptoms.

The Hallar and Onodi ethmoid air-cells are well studied in the recent papers. In our study the Hallar air-cell is about the average of the findings of the other studies. While the Onodi air-cell found to be higher than most of the other studies, except two studies showed even higher incidence of this variation, one was conducted in the Eastern Region of Saudi Arabi and the other in Hong Kong [4,8]. The lateral pneumatization of sphenoid sinus is two studies [6,8]. One of them actually mentioned the clinoid process pneumatization which showed a lower incidence than our sample. The other one reported the incidence of sphenoid sinus pneumatization laterally where the incidence was also lower than our sample findings.

The position and dehiscence of anterior and posterior ethmoid artery is not well studied in the papers tackled the various anatomical variations. In our sample we found it running within the anterior ethmoid air-cells in about the third. Most of them with thin or no bony canal. While the posterior ethmoid artery is almost always protected with bony canal. But in minority of cases it was running within the sinus cavity. The depth of the cribriform plate of ethmoid, the Keros classification in our sample is comparable to most of the other studies where type II is the most predominant type.

Among the reviewed papers, the internal carotid artery canal dehiscence is mentioned in two studies only [4,8]. The incidence of dehiscence is significantly higher in our candidates. The optic nerve canal dehiscence also found

to be much more in our candidates in comparison to the other two studies reported it [5,8]. There is very important to take care of while reviewing and planning endoscopic sinus surgery in our region. While the sphenoid intersinus septum found to be mainly centrally positioned with lower incidence of attachment to internal carotid artery canal, but higher incidence of attachment to the optic canal.

Conclusion

The anatomical variation of nose and paranasal sinuses is very important to be identified preoperatively. These variations found to be different among regions and countries. In our study, we found differences in very risky parts from what is mentioned in other studies, in

References

1. Yarlagadda Anuradha, Murthy J V R, Prasad MHM, Krishna A (2015) Novel method for human age group classification based on correlation fractal dimension of facial edges. *Journal of King Saud University-Computer and Information Sciences* 27 (4): 468-476.
2. Lebowitz RA, Terk A, Jacobs JB, Holliday RA (2001) Asymmetry of the ethmoid roof: analysis using coronal computed tomography. *Laryngoscope* 111(12): 2122-2124.
3. Başak S, Akdilli A, Karaman CZ, Kunt T (2000) Assessment of some important anatomical variations and dangerous areas of the paranasal sinuses by computed tomography in children. *Int J Pediatr Otorhinolaryngol* 55(2): 81-89.
4. Alrumaih RA, Mona M Ashoor, Ahmed A Ob (2016) Radiological sinonasal anatomy. Exploring the Saudi population. *Saudi Med J* 37: 521-526.
5. Al Abri R, Bhargava D, Al-Bassam W, Al Badaai Y, Sawhney S (2014) Clinically significant anatomical variants of the paranasal sinuses. *Oman Med J* 29(2): 110-113.
6. Nouraei SA, Elisay AR, Dimarco A, Abdi R, Majidi H, et al. (2009) Variations in paranasal sinus anatomy: implications for the pathophysiology of chronic rhinosinusitis and safety of endoscopic sinus surgery. *J Otolaryngol Head Neck Surg* 38(1): 32-37.
7. Perez Pinas I, Sabate J, Carmona A, Catalina-Herrera CJ, Jimenez Castellanos J (2000) Anatomical variations in the human paranasal sinus region studied by CT. *The Journal of Anatomy* 197(2): 221-227.
8. Badia L, Lund VJ, Wei W, Ho WK (2005) Ethnic variation in sinonasal anatomy on CT-scanning. *Rhinology* 43(3): 210.
9. Lerdlum S, Vachiranubhap B (2005) Prevalence of anatomic variation demonstrated on screening sinus computed tomography and clinical correlation. *Journal of the Medical Association of Thailand Chotmaihet thangphaet* 88: S110-S115.
10. Dua K, Chopra H, Khurana AS, Munjal M (2005) CT scan variations in chronic sinusitis. *Indian Journal of Radiology and Imaging* 15(3): 315.
11. Caughey RJ, Jameson MJ, Gross CW, Han JK (2005) Anatomic risk factors for sinus disease: fact or fiction? *American journal of rhinology* 19(4): 334-339.
12. Adeel M, Rajput MS, Akhter S, Ikram M, Arain A, et al. (2013) Anatomical variations of nose and para-nasal sinuses; CT scan review. *Journal of the Pakistan Medical Association* 63(3): 317.
13. Al-Qudah MA (2010) Anatomical variations in sinonasal region: A computer tomography (CT) study. *J Med J* 44(3): 290-297.

14. Mamatha H, Shamasundar NM, Bharathi MB, Prasanna LC (2010) Variations of ostiomeatal complex and its applied anatomy: a CT scan study. *Indian journal of science and technology* 3(8): 904-907.
15. Fadda GL, Rosso S, Aversa S, Petrelli A, Ondolo C, et al. (2012) Multiparametric statistical correlations between paranasal sinus anatomic variations and chronic rhinosinusitis. *Acta Otorhinolaryngologica Italica* 32(4): 244-251.
16. Adeel M, Rajput MS, Akhter S, Ikram M, Arain A, et al. (2013) Anatomical variations of nose and para nasal sinuses; CT scan review. *Journal of the Pakistan Medical Association* 63(3): 317.
17. Roman RA, Hedeşiu M, Gersak M, Fidan F, Băciuş G, Băciuş M (2016) Assessing the prevalence of paranasal sinuses anatomical variants in patients with sinusitis using Cone Beam Computer Tomography. *Clujul Medical* 89(3): 423.



This work is licensed under Creative Commons Attribution 4.0 License
DOI: [10.19080/GJO.2018.14.555877](https://doi.org/10.19080/GJO.2018.14.555877)

**Your next submission with Juniper Publishers
will reach you the below assets**

- Quality Editorial service
- Swift Peer Review
- Reprints availability
- E-prints Service
- Manuscript Podcast for convenient understanding
- Global attainment for your research
- Manuscript accessibility in different formats
(Pdf, E-pub, Full Text, Audio)
- Unceasing customer service

Track the below URL for one-step submission
<https://juniperpublishers.com/online-submission.php>