

Case Report
Volume 3 Issue 3 - September 2017
DOI: 10.19080/JDVS.2017.03.555612

Dairy and Vet Sci J

Copyright © All rights are reserved by Ana Luisa S Valente

# Tarsus-Metarsus Duplication and Polydactyly in Wild Greater Rhea, *Rhea Americana*, from South Brazil - Case Report



Ana Luisa S Valente<sup>1\*</sup>, Rodrigo K Brauner<sup>1</sup>, Ana Paula Albano<sup>2</sup>, Marco A Coimbra<sup>2</sup>, Luis P Carapeto<sup>3</sup>, Alice T. Meirelles Leite<sup>4</sup>

<sup>1</sup>Depto. Morfologia -Universidade Federal do Rio Grande, Brazil

<sup>2</sup>Núcleo de Reabilitação da Fauna Silvestre - Universidade Federal do Rio Grande, Brazil

<sup>3</sup>Hospital Veterinário - Universidade Federal do Rio Grande, Brazil

<sup>4</sup>Biotério Central, Universidade Federal do Rio Grande, Brazil

Submission: June 26, 2017; Published: September 08, 2017

\*Corresponding author: Ana Luisa S Valente, Instituto de Biologia, Depto. Morfologia-Universidade Federal de Pelotas, Campus Universitário, S/N

- CEP 96160-000 Capão do Leão, RS, Brazil. CP 354, Tel: +55 53 32757339/7323, +555332757169. Email: schifinoval@hotmail.com

#### Abstract

Polydactyly is recorded in several domestic and wild animal species. In birds, this anomaly is caused due to the expression of a dominant autossomicalel being recorded in chicken, farmed ostriches and rapine birds. This report relates limbs' malformation in a wild greater rhea chick from South Brazil. The animal could not sustain the body on its legs and had strong bilateral ankylosis in the lateral tarsal-metatarsal joints. Radiography and necropsy reveled in both feet the presence of tarsal-metatarsal bones partially duplicate and the presence of six fingers in the right foot and seven in the left one. The presence of the hallux in the left wing was observed which was doubled in the right wing. Special attention should be done to specimens coming from a wild population, with the control of the occurrence of new cases in order to assess possible changes in gene frequencies in natural populations.

Keywords: Polidactyly; Malformation; Rhea Americana

#### Introduction

Polydactyly is a well studied congenital deformities observed in newborns that may involves the presence of more than the usual number of digits mainly in the upper extremities. In animals, this condition is recorded in several species such cats, dogs, guinea pigs, fowl, tortoises and birds [1-3]. It is important to note that each species has its own unique characteristics and different modes of inheritance. Polydactyly in the cat is most similar to that seen in the fowl, with exception of the mirror imaging seen in the latter [3]. In birds, this anomaly is caused due to the expression of a dominant autossomicalel [4] being recorded in chicken and rapine birds [3-5]. The greater rhea, Rhea Americana, is a common species in Brazil. Five subspecies are recognized being Rhea Americana intermedius those found in wild population from southeastern Brazil and Uruguay [6,7]. Rheas are great birds that have not flight capacity. Unlike most birds there have only three digits in the foot [8] and the absence of the halux (alula) in the forelimbs [9]. None published data

about polydactyly in rheas was found. This paper reports a case of polydactyly in chicken greater rhea, from the municipality of Rio Grande, Rio Grande do Sul State, Brazil (32°02'26S-52°18'130) conducted to the Center for Rehabilitation of Wildlife (NURFS-CETAS-IBAMA) from Federal University of Pelotas (UFPEL).

#### **Case Details**

The bird was found by a farmer and have about two weeks of age. The animal could not sustain the body on its legs and had strong bilateral ankylosis in the lateral tarsal-metatarsal joints. The bird was radio graphed and the veterinarians decided for euthanasia and necropsy. Anatomical dissections of the fore and hind limbs were performed. The corpse of a normal specimen with same age was also dissected and used as reference. The organs of the bird with mal-formations have not presented other morphological changes or pathologies than those found in the limbs. In both feet was observed the presence

of tarsal-metatarsal bones partially duplicate and the presence of six fingers in the right foot and seven in the left one (Figure 1). Radiographic image is presented in the Figure 2. Presence of the hallux in the left wing was observed. In the right wing, the specimen showed doubling of this finger (hallux) (Figure 3).



Figure 1: Lateral view of the left foot of greater rhea chick with polydactilyly.

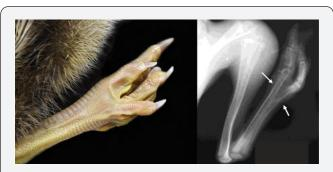

Figure 2: Right foot of greater rhea chick with polydactilyly (A). Radiographic image of the right foot showing the tarsometartasus duplication (B).

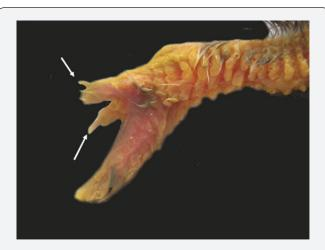

Figure 3: Right wing of greater rhea chick with polydactyly. Arrows indicate the doubled hallux.

#### Discussion

Limbs deformities including tibiotarsal rotation and rolled toes have been recorded in farmed ostrich chicks [10]. These malformations may be attributed to the genetic failure, nutritional deficiency and unsuitable housing of eggs during the incubation period [8]. The incidence of this problems is eventual and the specific etiology is already unknown [8]. Rheas are taxonomically distinct of ostriches, they are known to have three fingers and tarso-metatarsus with three pairs of condyles, each hinged to a finger. They are anisodactyl birds with absence of the hallux. No previous record of polydactyl was found in the greater rhea, although they have been cited in Strutio camellus [10,11]. In fowls (Gallus g. domesticus) similar description of polydactyly was described as "duplicate" because of the apparent duplication of the foot and toe. In that species duplication of the alulae also occurs, such as that observed in this study and the anomaly is usually lethal and derived from a homozygous dominant gene [4,12]. Special attention should be done to specimens coming from a wild population, with the control of the occurrence of new cases in order to assess possible changes in gene frequencies in natural populations.

#### References

- 1. Danforth CH (1947) Heredity of polydactyly in the cat. Journal of Heredity 38: 107-112.
- Sakai WH (2006) Polydactyly in a Vaux's swift Wilson J Ornithol. 118: 424-426.
- 3. Trinkaus K , Muller F, Kaleta EF (1999) Polydaktylie bei einem Turmfalken (Falcotinnunculus tinnunculus Linne (1758)-ein Fallbericht. Z Jagdwiss 45: 66-72.
- 4. Warren DC (1943) Inheritance of polydactylism in the fowl. Manhattan: Kansas Agricultural Experiment Station pp. 217-231.
- 5. Chandler RM (1992) Polydactyly in a common nighthawk. Kansas Ornithol Soc Bull 43: 17.
- Schommer M (1999) Rhea americana Animal Diversity Web. Accessed March 28, 2011.
- Arbalo E, Gravino JL (1999) Aves del Uruguay: manual ornitológico Montevideo. Livrería Peri pp. 466.
- 8. Stewart JW (1994) Ratites. In: Ritchie BR; Harrison GJ, Harrison LR Avian medicine, principles and application. Lake Worth, Florida: Wingers Publishings pp. 1284-1326.
- 9. Lockley MG, Li R Harris, JD Matsukawa, M and Liu M (2007) Earliet zygodactyl bird feet: evidence from Early Cretaceous roadrunner-like tracks. Naturwisenschaften 94: 657-665.
- 10. Mushi EZ, Binta MG, Chabo RG, Isa JF, Phuti MS (1999) Limb deformities of farmed ostrich (Struthio camelus) chicks in Botswana. Trop Anim Health Prod 31: 397-404.
- 11. Pourlis AF (2011) Developmental Malformations in Avian Species. Manifestations of Unknown or Genetic Etiology-A Review. Asian Journal of Animal and Veterinary Advances 6: 401-415.
- 12. Fox NC (1989) A unilateral extra digit in a wild common buzzard (Buteo buteo). AvianPathol 18: 193-195.

### Journal of Dairy and Veterinary Sciences



This work is licensed under Creative Commons Attribution 4.0 Licens

DOI: 10.19080/JDVS.2017.03.555612

## Your next submission with Juniper Publishers will reach you the below assets

- Quality Editorial service
- Swift Peer Review
- · Reprints availability
- E-prints ServiceManuscript Podcast for convenient understanding
- Global attainment for your research
- Manuscript accessibility in different formats ( Pdf, E-pub, Full Text, Audio)
- Unceasing customer service

Track the below URL for one-step submission https://juniperpublishers.com/online-submission.php